Pedunculated Origin of Intraoral Fibrolipoma – Report of A Rare Case and Systematic Quantitative Literature Review

Case Report

Arijit Jotdar^a, Annanya Soni^b, Vinita Paswan^c and Anna Singh^d

Department of ^{a,b,d}Otorhinolaryngology & Head-neck surgery, ^cPathology, All India Institute of Medical Sciences, Raebareli, Uttar Pradesh, India, PIN code – 229405.

ABSTRACT

Lipoma is a benign mesenchymal tumour that rarely develops intraorally. Intraoral lipoma usually presents as a slow-growing, painless mass, occasionally interfering with speech and mastication. Here we describe a patient with pedunculated intraoral lipoma causing speech and mastication difficulties. A 48-year-old gentleman presented with a slow-growing, painless intraoral mass causing discomfort while chewing and talking. The mass originated from the buccal mucosa through a thin peduncle. We excised the tumour entirely from its root. Histopathologically it was diagnosed as fibrolipoma. We also conducted a systematic quantitative review of the PubMed database following PRISMA guidelines using specific sets of keywords and defined inclusion and exclusion criteria. Total 44 relevant articles were identified comprising of 175 patients. Their demographic and clinical profiles are described. Most common site of origin is buccal mucosa followed by tongue and lips. The presenting symptoms vary according to the intraoral location of the lesion. Pedunculated origin of intraoral lipoma is an extremely rare presentation. It is difficult to diagnose clinically, but a high degree of clinical suspicion helps in dealing with such cases.

Key Words: Lipoma, mouth, oral, pathology, surgery. **Received:** 16 October 2022, Accepted: 6 January 2024

Corresponding Author: Arijit Jotdar, MD, Department of Otorhinolaryngology & Head-neck surgery, All India Institute of

Medical Sciences, Raebareli, Uttar Pradesh, India. Tel.: +91-9836896184, E-mail: arijitjotdar@gmail.com

ISSN: 2090-0740, 2024

INTRODUCTION

Lipoma is a benign mesenchymal neoplasm composed primarily of mature adipocytes. About 15 to 20% of lipoma arise in the head and neck region[1]. Incidence of intraoral lipoma is even rare (1 to 4% only)[1]. While diagnosing such a case, other tumours of mesenchymal origin such as neurofibroma, schwannoma, lymphoma, haemangioma, and lymphangioma should also be kept in mind^[2]. Lipoma usually presents as a painless, soft to firm palpable swelling that rarely causes significant symptoms other than the cosmetic defect. But intraoral lipoma may occasionally impair the functions of mastication, speech, and even swallowing depending on its intraoral location^[3, 4]. Histologically, lipoma can be classified into classic lipoma, fibrolipoma, chondrolipoma, sialolipoma, spindle cell lipoma and osteolipoma^[1]. Surgical excision of the mass is the treatment of choice. The final confirmation of the diagnosis is made by histopathological examination.

Case Report:

A 48-year-old gentleman presented with a swelling inside the oral cavity on the right side for the last ten years. It was interfering with his mastication and speech.

He had a history of chewing tobacco products for the last 20 years. There was no history of any alcoholism or substance abuse. Externally no swelling was found over the cheek. Intraoral examination revealed a smooth, pink coloured, pedunculated, mobile mass arising from the right side of the buccal mucosa adjacent to the lower gingivolabial sulcus (Figure 1). The mass was smooth surfaced, non-tender, and soft to firm in consistency. It was free inside the oral cavity, and the only attachment was to the buccal mucosa through the peduncle (Figure 2). The adjacent areas of the buccal mucosa, tongue, and gingivolabial sulcus were unremarkable. The rest of the oral, oropharyngeal, and laryngeal structures did not reveal any abnormality. No cervical lymph node was palpable clinically. We performed the surgical resection of the mass from the root of the peduncle under local anaesthesia. The surgical incision was sutured with 3-0 Vicryl (Ethicon Inc, polyglactin 910, cutting edge). It was a 2.2×3.2 cm smooth mucosa-covered mass (Figure 3). The histopathological examination revealed mature adipose tissue interspersed with broad bands of dense connective tissue, thus confirming the diagnosis of fibrolipoma (Figure 4). No recurrence was seen after six months of follow-up.

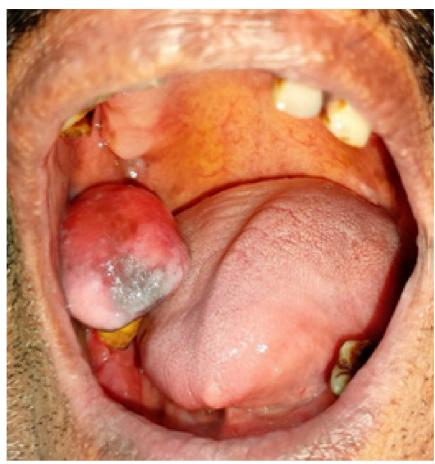

Fig. 1: Smooth surface, pink coloured mass inside the oral cavity adjacent to the tongue

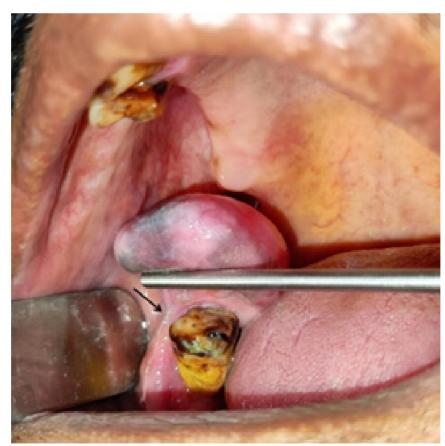

 $\textbf{Fig. 2:} \ \, \textbf{Intraoral mass arising from the buccal mucosa through a thin peduncle (Black arrow)}$

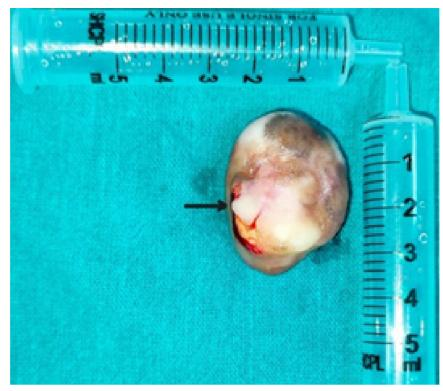

Fig. 3: Intraoral mass after surgical excision (3.2 * 2.2 cm). Black arrow shows the cut-end of the peduncle.

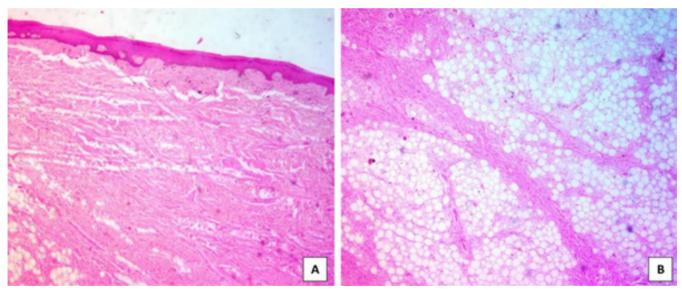

Fig. 4 A: Histological sections revealed stratified squamous epithelium with underlying fibrous connective tissue showing bundles of collagen fibers arranged in a haphazard manner with few lobules of adipocytes (hematoxylin and eosin stain, ×4). B. Deeper areas of the section show mature adipose tissue interspersed by broad bands of dense connective tissue (hematoxylin and eosin stain, ×10).

DISCUSSION

Lipoma is a benign mesenchymal neoplasm composed primarily of mature adipocytes. Incidence of intraoral lipoma is rare (1 to 4% only)^[1].

We conducted an extensive literature search in the PubMed database pursuant to the Preferred Reporting Items for Systematic Reviews and Meta-analyses (PRISMA) statement. The database was accessed

on 14th July, 2022 using Google chrome browser (Google, USA) using three separate sets of keywords: (fibrolipoma) AND (oral cavity), (fibrolipoma) AND (intraoral) and (fibrolipoma) AND (oropharynx). The collective list of the articles was scanned to remove the duplicates. The exclusion criteria comprised of non-English literature articles, animal studies and articles describing expert opinion rather than patient centric data (Figure 5). We only included those articles describing fibrolipoma in the intraoral locations (oral cavity and oropharynx). Other histologic variants

of intraoral lipomatous tumours were excluded to confine the search results only to 'fibrolipoma'. Lastly, we excluded the articles with incomplete or no information about demographic profile of the patients and/ or location/nature of the lesions. We also scanned the reference section of the selected articles to expand the scope of the search. All the authors independently extracted data from the selected articles and the collective data was compiled.

Thirty case reports and fourteen case series, published between 1954 to 2022 were included in our review^[5-48]. Total number of patients was 175. Mean age of the patients was 49.52 ± 20.26 years with a slight female preponderance. Regarding the duration, nature and dimension of the lesions, data were available for 35, 15 and 39 articles respectively. Median duration of the intraoral fibrolipoma was 24 months (IQR = 47.5). Information was available for 17 pedunculated and 18 sessile lesions. The mean dimension of all the lesions was 2.35 ± 2.39 cm, the largest lesion having a maximum dimension of 16.7 cm (Table 1).

Regarding the intraoral location maximum number of lesions arose from the buccal mucosa (41%), followed by tongue (12%), lips (11%), buccal sulcus (8%), floor of mouth (6%) and palate (6%) (Table 2). The symptoms varied with the location of the lesions. Most of the lesions arising from intraoral subsites remained unnoticed for a long duration, only to be discovered while chewing or swallowing. But the lesions with nasopharyngeal origin presented with progressive nasal obstruction, conductive hearing loss, snoring and breathing difficulties. The largest lesion of nasopharyngeal origin had the maximum

dimension of 6.5 cm that extended from nasopharynx to hypopharynx causing breathing and swallowing difficulties. All the patients were treated by surgical excision of the intraoral lesion by different approaches. Simple intraoral approach was sufficient for the lesions confined to the oral cavity. But for the nasopharyngeal lesions often a combined transnasal endoscopic and intraoral approach was necessary.

Intraoral lipoma may occasionally impair the functions of mastication, speech, and even swallowing depending on its location^[3,4]. In our patient, the lipoma originated from the buccal mucosa close to the lower gingivolabial sulcus. But surprisingly, it was attached to the buccal mucosa only through a thin peduncle. The rest of the mass was mobile inside the oral cavity with the axis of movement around the peduncle. It was very close to the tongue; hence the movements often hampered the tongue movements. It also interfered with the speech and mastication of the patient and was the reason for his discomfort. After surgical excision, it was diagnosed as a case of fibrolipoma in the histopathological sections.

This was a very unusual presentation of intraoral lipoma where the entire attachment was dependent on a thin peduncle, and the rest of the mass was mobile inside the oral cavity. One such case of pedunculated intraoral lipoma was described by Shah KM *et al.*^[49]. This type of intraoral exophytic mass is difficult to diagnose clinically due to its atypical presentation. Therefore, excisional biopsy with histopathological confirmation is the treatment of choice. A high degree of clinical suspicion is warranted while dealing with such cases.

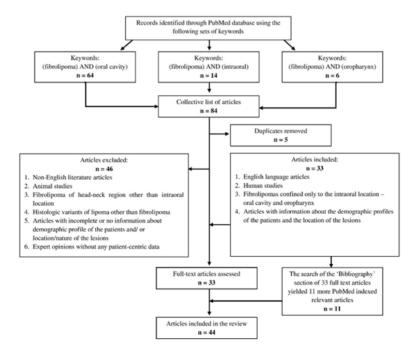

Fig. 5: PRISMA flowchart

Table 1: Demographics and clinical characteristics of patients with intraoral fibrolipoma

Age (years)	$49.52 \pm 20.26 \text{ (Mean} \pm \text{SD)}$
Gender	Male: Female – 9: 10
Duration (months) (Data available for 35 articles)	Median – 24 Interquartile range – 47.5
Nature (Data available for 15 articles)	
Pedunculated	17
Sessile	18
Dimension (cm) (Data available for 39 articles)	2.35 ± 2.39 (Mean \pm SD)

Table 2: Location of the intraoral fibrolipoma

Location	Number of patients
Buccal mucosa	72
Gingiva	8
Buccal sulcus	14
Floor of mouth	11
Lips	19
Tongue	21
Gingivo-labial sulcus	1
Retromolar area	6
Tonsillar fossa	2
Palate	11
Vestibule	5
Nasopharynx	3
Posterior oropharyngeal wall	1
Palpable inside mouth	1

CONFLICT OF INTEREST

There are no conflicts of interest.

REFERENCES

- 1. Amale KA, Chaudhari NT, Bafna SS, Umarji HR. Fibrolipoma: A rare entity Case series. J Indian Acad Oral Med Radiol 2015;27:588-92.
- Mortazavi H, Safi Y, Baharvand M, Rahmani S, Jafari S. Peripheral Exophytic Oral Lesions: A Clinical Decision Tree. Int J Dent. 2017;2017;9193831. doi: 10.1155/2017/9193831
- 3. Kamil WNWA, Zainal M, Omar AF, Jamaluddin TIBT, Ahmad MS. Speech and mastication difficulties following treatment by a "street dentist": A case of oral lipoma. Spec Care Dentist. 2021 Jan;41(1):129-134. doi: 10.1111/scd.12536
- 4. Santos LC, Wanderley Rocha SM, Carvalho CN, Oliveira EP, Neves DF. Intraoral lipoma: an

- atypical case. Braz J Otorhinolaryngol. 2011 Sep-Oct;77(5):676. English, Portuguese. doi: 10.1590/s1808-86942011000500024
- 5. BRUCE KW, ROYER RQ. Lipoma of the oral cavity; report of three cases. Oral Surg Oral Med Oral Pathol. 1954 Sep;7(9):930-8. doi: 10.1016/0030-4220(54)90290-x
- VAZIRANI SJ, DEVORE DT. Fibrolipoma of the oral cavity; report of a case. Oral Surg Oral Med Oral Pathol. 1958 Apr;11(4):355-8. doi: 10.1016/0030-4220(58)90071-9
- 7. MARFINO NR. Developing fibrolipoma of the free gingiva. Oral Surg Oral Med Oral Pathol. 1959 Apr;12(4):489-92. doi: 10.1016/0030-4220(59)90060-x
- 8. BLAKE H, BLAKE FS. Lipoma in the floor of the mouth: report of a case. Oral Surg Oral Med Oral Pathol. 1959 Dec;12:1436-8. doi: 10.1016/0030-4220(59)90263-4
- 9. TOTO PD, CHOUKAS N. Fibrolipoma of the buccal mucosa. Oral Surg Oral Med Oral Pathol. 1962 Dec;15:1423-5. doi: 10.1016/0030-4220(62)90403-6
- 10. MacGregor AJ, Dyson DP. Oral lipoma. A review of the literature and report of twelve new cases. Oral Surg Oral Med Oral Pathol. 1966 Jun;21(6):770-7. doi: 10.1016/0030-4220(66)90100-9
- 11. Panders AK, Scherpenisse LA. Oral lipoma. Br J Oral Surg. 1967 Jul;5(1):33-41. doi: 10.1016/s0007-117x(67)80051-9
- 12. Horton JE. Lipomas of the tongue. Report of a fibrolipoma. Oral Surg Oral Med Oral Pathol. 1968 Jun;25(6):914-8. doi: 10.1016/0030-4220(68)90170-9
- 13. Lekkas C, van Hoof R. Lipoma of the tongue. Oral Surg Oral Med Oral Pathol. 1979 Sep;48(3):214-5. doi: 10.1016/0030-4220(79)90005-7
- 14. Kiehl RL. Oral fibrolipoma beneath complete mandibular denture. J Am Dent Assoc. 1980 Apr;100(4):561-2. doi: 10.14219/jada. archive.1980.0139
- 15. de Visscher JG. Lipomas and fibrolipomas of the oral cavity. J Maxillofac Surg. 1982 Aug; 10(3):177-81. doi: 10.1016/s0301-0503(82)80036-2

- Gallagher DM, Goldman E, Schaffer SD. Fibrolipoma of the cheek in a child. J Oral Maxillofac Surg. 1982 Dec;40(12):824-7. doi: 10.1016/0278-2391(82)90184-7
- 17. Kennedy KS, Wotowic PJ, St John JN. Parapharyngeal fibrolipoma. Head Neck. 1990 Jan-Feb;12(1):84-7. doi: 10.1002/hed.2880120113
- 18. Epivatianos A, Markopoulos AK, Papanayotou P. Benign tumors of adipose tissue of the oral cavity: a clinicopathologic study of 13 cases. J Oral Maxillofac Surg. 2000 Oct;58(10):1113-7; discussion 1118. doi: 10.1053/joms.2000.9568
- 19. Fregnani ER, Pires FR, Falzoni R, Lopes MA, Vargas PA. Lipomas of the oral cavity: clinical findings, histological classification and proliferative activity of 46 cases. Int J Oral Maxillofac Surg. 2003 Feb;32(1):49-53. doi: 10.1054/ijom.2002.0317
- 20. Biswas S, Kundu IN. Giant fibrolipoma of the oral cavity. Indian J Otolaryngol Head Neck Surg. 2004 Apr;56(2):118-9. doi: 10.1007/BF02974311
- 21. Bandéca MC, de Pádua JM, Nadalin MR, Ozório JE, Silva-Sousa YT, da Cruz Perez DE. Oral soft tissue lipomas: a case series. J Can Dent Assoc. 2007 Jun;73(5):431-4
- 22. Capodiferro S, Maiorano E, Scarpelli F, Favia G. Fibrolipoma of the lip treated by diode laser surgery: a case report. J Med Case Rep. 2008 Sep 12; 2:301. doi: 10.1186/1752-1947-2-301
- 23. Juliasse LE, Nonaka CF, Pinto LP, Freitas Rde A, Miguel MC. Lipomas of the oral cavity: clinical and histopathologic study of 41 cases in a Brazilian population. Eur Arch Otorhinolaryngol. 2010 Mar;267(3):459-65. doi: 10.1007/s00405-009-1010-z. Epub 2009 Jun 27
- Kumaraswamy S, Madan N, Keerthi R, Shakti S. Lipomas of oral cavity: case reports with review of literature. J Maxillofac Oral Surg. 2009 Dec;8(4):394-7. doi: 10.1007/s12663-009-0096-6. Epub 2010 Apr 24
- 25. Manjunatha BS, Pateel GS, Shah V. Oral fibrolipoma-a rare histological entity: report of 3 cases and review of literature. J Dent (Tehran). 2010 Fall;7(4):226-31. Epub 2010 Sep 30
- 26. Studart-Soares EC, Costa FW, Sousa FB, Alves AP, Osterne RL. Oral lipomas in a Brazilian population: a 10-year study and analysis of 450

- cases reported in the literature. Med Oral Patol Oral Cir Bucal. 2010 Sep 1;15(5):e691-6. doi: 10.4317/medoral.15.e691
- 27. Nandakumar R, Inchara YK, D' Souza O, Sreenivas V, Mohanty S. Fibrolipoma of the tonsil. Indian J Pathol Microbiol. 2010 Jul-Sep;53(3):562-3. doi: 10.4103/0377-4929.68275
- 28. Allon I, Aballo S, Dayan D, Vered M. Lipomatous tumors of the oral mucosa: histomorphological, histochemical and immunohistochemical features. Acta Histochem. 2011 Dec;113(8):803-9. doi: 10.1016/j.acthis.2010.11.010. Epub 2011 Mar 3
- 29. Manor E, Sion-Vardy N, Joshua BZ, Bodner L. Oral lipoma: analysis of 58 new cases and review of the literature. Ann Diagn Pathol. 2011 Aug;15(4):257-61. doi: 10.1016/j.anndiagpath.2011.01.003. Epub 2011 Mar 29
- 30. Khubchandani M, Thosar NR, Bahadure RN, Baliga MS, Gaikwad RN. Fibrolipoma of buccal mucosa. Contemp Clin Dent. 2012 Apr;3(Suppl 1):S112-4. doi: 10.4103/0976-237X.95119
- 31. Kumar N, Mittal M, Sinha M, Thukral B. Neural fibrolipoma in pharyngeal mucosal space: A rare occurrence. Indian J Radiol Imaging. 2012 Oct;22(4):358-60. doi: 10.4103/0971-3026.111491
- 32. Thakur JS, Saluja M, Sharma DR, Mohindroo NK. Fibrolipoma of the eustachian ostium. BMJ Case Rep. 2013 Feb 25;2013:bcr2013008794. doi: 10.1136/bcr-2013-008794
- 33. Pereira T, Shetty S, Sapdhare S, Tamgadge A. Oral fibrolipoma: a rare histological variant. Indian J Dent Res. 2014 Sep-Oct;25(5):672-4. doi: 10.4103/0970-9290.147123
- 34. Shi J, Zhang J, Ding M, Cao Q. Lower lip cleft, bifid tongue and fibrolipoma: a case report of rare congenital anomaly. Br J Oral Maxillofac Surg. 2014 Sep;52(7):e36-8. doi: 10.1016/j. bjoms.2014.04.003. Epub 2014 May 14
- 35. Iaconetta G, Friscia M, Cecere A, Romano A, Orabona GD, Califano L. Rare fibrolipoma of the tongue: a case report. J Med Case Rep. 2015 Aug 21;9:177. doi: 10.1186/s13256-015-0653-1
- 36. Naruse T, Yanamoto S, Yamada S, Rokutanda S, Kawakita A, Takahashi H, Matsushita Y, Hayashida S, Imayama N, Morishita K, Yamashita K, Kawasaki G, Umeda M. Lipomas

- of the oral cavity: clinicopathological and immunohistochemical study of 24 cases and review of the literature. Indian J Otolaryngol Head Neck Surg. 2015 Mar;67(Suppl 1):67-73. doi: 10.1007/s12070-014-0765-8. Epub 2014 Aug 20
- 37. Iwase M, Saida N, Tanaka Y. Fibrolipoma of the Buccal Mucosa: A Case Report and Review of the Literature. Case Rep Pathol. 2016;2016:5060964. doi: 10.1155/2016/5060964. Epub 2016 Jan 17
- 38. Devi AN, Sowbhagya MB, Balaji P, Mahesh Kumar TS. An uncommon case of fibrolipoma. Indian J Dent Res. 2017 Nov-Dec;28(6):699-701. doi: 10.4103/ijdr.IJDR 718 16
- 39. Mungul S, Maharaj S, Masege SD. Lingual Fibrolipoma A rare clinicopathological entity. S Afr J Surg. 2017 Jun;55(2):36
- Pippi R, Santoro M, Patini R. Fibrolipoma of the Oral Cavity: Treatment Choice in a Case with an Unusual Location. J Clin Diagn Res. 2017 May;11(5):ZJ07-ZJ08. doi: 10.7860/ JCDR/2017/25331.9890. Epub 2017 May 1
- 41. Phulari RG, Soni V, Talegaon TP, Bakutra G. Oral fibrolipoma: A report of two cases and review of literature. Indian J Dent Res. 2018 Jul-Aug;29(4):513-516. doi: 10.4103/ijdr. IJDR 730 16
- 42. Dastoor PP, Patil RU, Singh Chauhan R, Palaskar SJ, Shah DR. Fibrolipoma on a Child's Lip: A Rare Clinical Finding. J Dent Child (Chic). 2018 Jan 15;85(1):36-39
- 43. Sethia R, Rawlins KW, Aljasser A, Nogan S, Elmaraghy CA, Wiet GJ. Pediatric nasopharyngeal fibrolipoma: A case report and review of the literature. Int J Pediatr Otorhinolaryngol. 2019 Oct;125:103-106. doi: 10.1016/j. ijporl.2019.06.024. Epub 2019 Jun 28

- 44. Hayashi K, Yamada S, Onda T, Shibahara T. A Case of Fibrolipoma of the Hard Palate. Bull Tokyo Dent Coll. 2020 Mar 12;61(1):53-60. doi: 10.2209/tdcpublication.2019-0010. Epub 2020 Feb 20
- 45. Pires FR, Souza L, Arruda R, Cantisano MH, Picciani BL, Dos Santos TC. Intraoral soft tissue lipomas: clinicopathological features from 91 cases diagnosed in a single Oral Pathology service. Med Oral Patol Oral Cir Bucal. 2021 Jan 1;26(1):e90-e96. doi: 10.4317/medoral.24023
- 46. Salih AM, Abdullah AM, Fatah ML, Abdulla BA, Mohammed SH, Kakamad FH. Fibrolipoma of the tongue; a case report with literature review. Ann Med Surg (Lond). 2021 Oct 30;72:102985. doi: 10.1016/j.amsu.2021.102985
- 47. Mansoor S, Yaqoob N, Haneef A, Sham S, Arain AA. Fibrolipoma of Tongue: A Rare Entity. J Coll Physicians Surg Pak. 2022 Jun;32(6):814-816. doi: 10.29271/jcpsp.2022.06.814
- 48. Tarifi AA, Al-Qutiesh BH, Badran KH, Al-Mallah HH, Medina JE. Transoral Endoscopic Resection of Oropharyngeal Pedunculated Giant Fibrolipoma Using Harmonic Scalpel: A Case Report. Ear Nose Throat J. 2022 Mar 24:1455613221086036. doi: 10.1177/01455613221086036
- 49. Shah KM. Twin pedunculated intraoral submucosal lipoma. BMJ Case Rep. 2013 Apr 30;2013:bcr2013009774. doi: 10.1136/bcr-2013-009774